# *Rangifer tarandus*



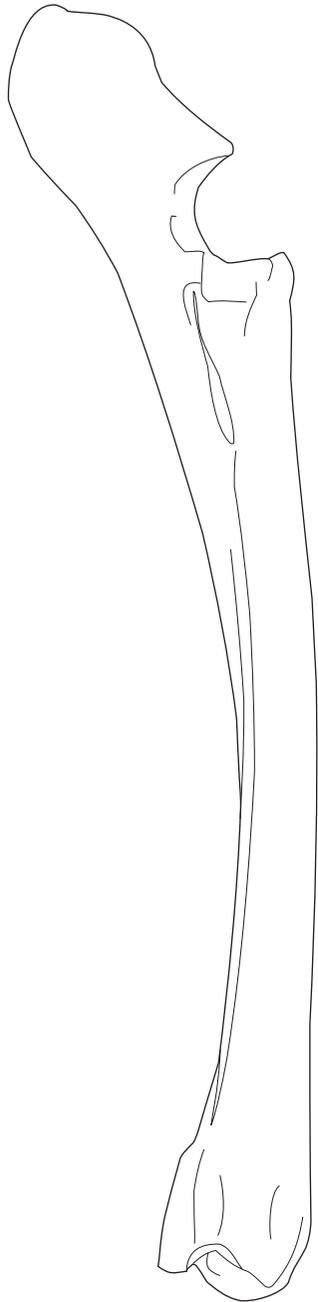

Radio-ulnaire droit  
(vue latérale)



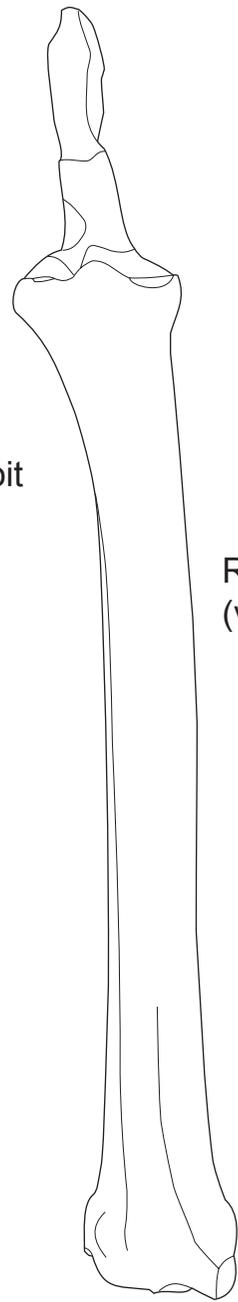

Radio-ulnaire droit  
(vue dorsale)



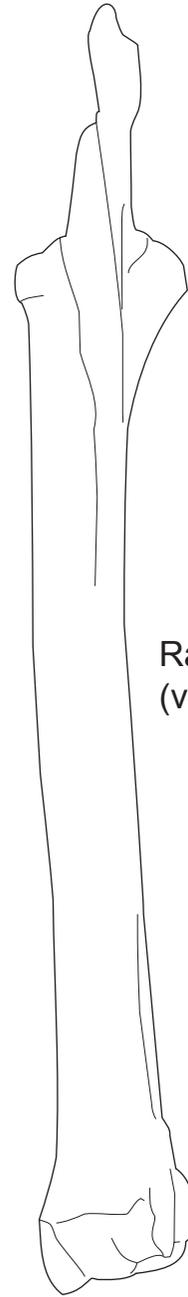

Radio-ulnaire droit  
(vue palmaire)



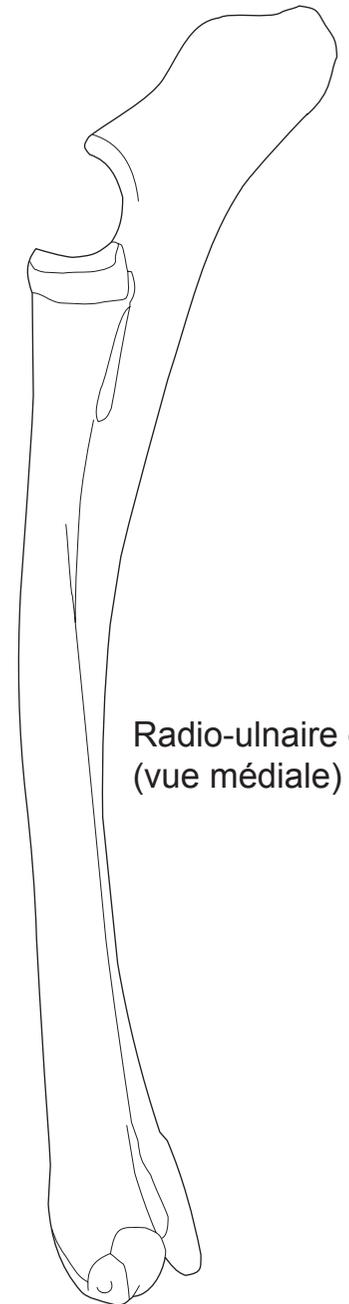

Radio-ulnaire droit  
(vue médiale)