Vue ventrale

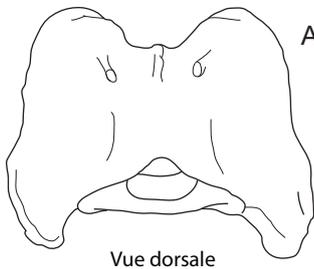

Vue dorsale

Atlas



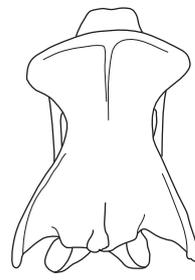

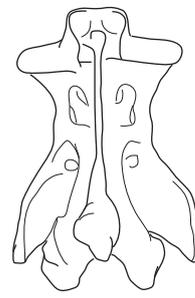

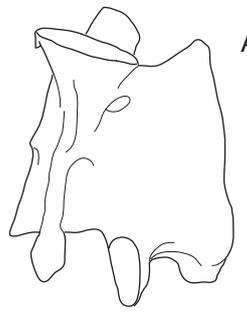

Axis



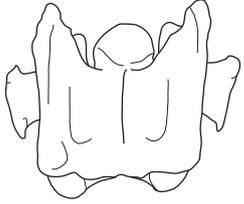

Cervicales



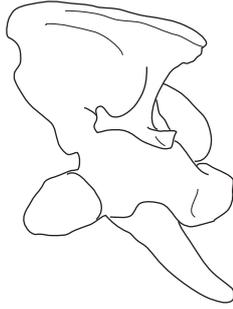

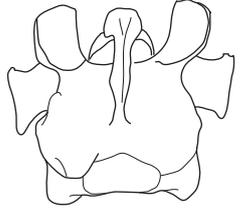

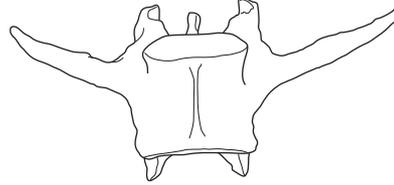

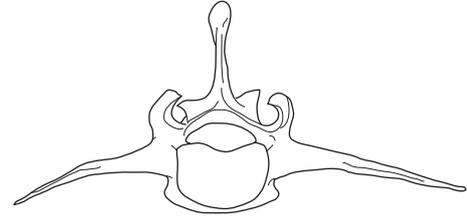

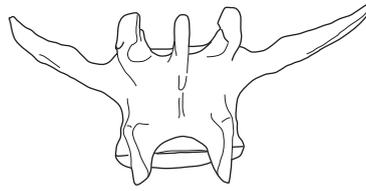

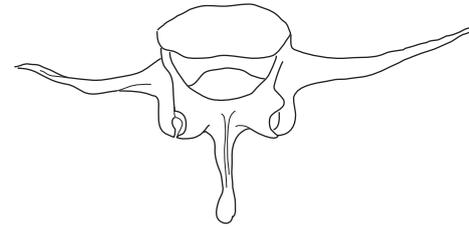

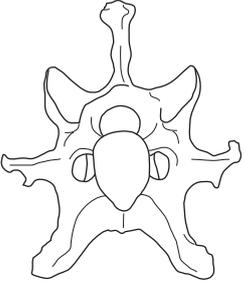

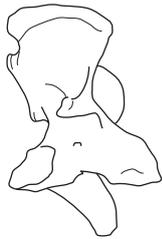

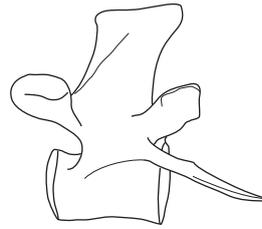

Lombaires



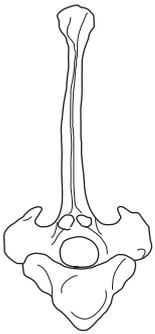

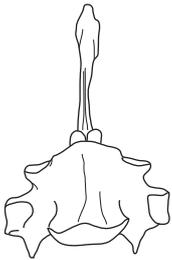

Thoraciques



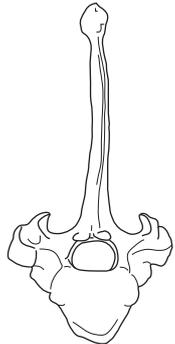

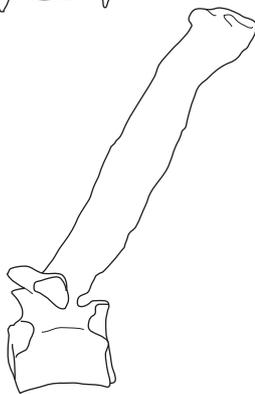

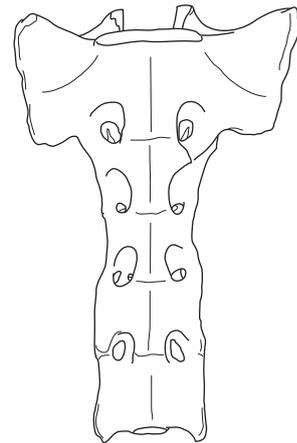

Sacrum